

# International Journal of Nephrology and Urological Disorders

### **Case Report**

## Abdominal Wall Endometrioma: A Case Report of The Clinical Presentation, Imaging Features, and Diagnosis.

Jason Diljohn, Fidel Rampersad\*, Arlana Bissoon, Paramanand Maharaj, Aaron Baldeosingh

Faculty of Medical Sciences, University of the West Indies (St Augustine Campus)

#### **A**bstract

The presence of functional endometrial tissue outside the endometrial cavity is defined as endometriosis. Although uncommon, endometrial tissue can become implanted into the abdominal wall musculature to form an endometrioma. Diagnosis is usually confirmed if there is the typical history of a mass in the abdominal wall after gynaecological surgery with symptoms that accompany menstruation. Tissue sampling confirms the histological diagnosis, but various imaging modalities (ultrasound, CT and MRI) can be used to further characterize and delineate these lesions. Herein we report the case of an abdominal wall endometrioma which was evaluated by various imaging modalities and eventual histological diagnosis was established by tissue sampling with ultrasound guided core needle biopsy.

Keywords: Endometriosis, Endometrioma, Caesarean Section, Abdominal Wall Mass, Rectus Abdominis Muscle, Ultrasound Guided Biopsy

#### \*Corresponding author: Fidel Rampersad

Faculty of Medical Sciences, University of the West Indies (St Augustine Campus).

E-mail: fidelrampersad@gmail.com

**Citation:** Fidel Rampersad et al. (2018). Abdominal Wall Endometrioma: A Case Report of The Clinical Presentation, Imaging Features, and Diagnosis. Int J Nep & Uro Dis, 2:1,01-05

**Copyright:** © 2018 Fidel Rampersad et al. This is an open-access article distributed under the terms of the Creative Commons Attribution License, which permits unrestricted use, distribution, and reproduction in any medium, provided the original author and source are credited.

#### **About Biocore Group**

Biocore is an Open Access Journal Publisher and International scientific event organizer which mainly focuses in all the elements of life sciences, medical research, and technology. Biocore is formed solely for exploring the scientific community with a good understanding of the different scientific achievements with a single click from any part of the world. Biocore committed to make genuine and reliable contributions to the scientific community by launching high quality and highly informative Scientific Journals. Our Scientific Conferences gives a path breaking strategies in the modern science and technology.

It is our motto to develop an online scientific platform with Peer Reviewed Scholarly Journals and Scientific Conferences with an esteemed Scientific Alliance by encouraging New Initiatives.

Received: December 28 2017, Accepted: January 12, 2018, Published: January 31, 2018

#### **Abbreviations**

CT: Computed Tomography; MRI: Magnetic Resonance Imaging, C-section: Caesarian section

#### **Background**

During gynaecological surgery, endometrial tissue can be introduced into the surgical wound. This condition is relatively uncommon but has been well described by numerous authors. The incidence between diagnosis and procedure varies but has been reported to occur between 4.5 years to 5.72 years, with some series even reporting it as early as three months after the surgical procedure [1].

Without the classical symptoms of a palpable mass and cyclical pain, this condition is commonly missed. Imaging modalities, including ultrasound, CT and MRI, may help in the differential diagnoses but their use is limited. Tissue sampling with ultrasound guided core biopsy provides a rapid diagnosis and excludes malignancy [2].

Medical management with hormonal therapy has not shown to be of consistent benefit and recurrence is common on cessation of treatment [3]. Wide local excision remains the treatment of choice. **Case presentation** 

A 36-year-old female presented to her Gynaecologist with severe left sided abdominal pain. The pain was localized to the left of the umbilicus and described as being 9/10 in severity. She experienced pain twice monthly and it usually lasted for a few days.

She has a past medical history of fibroids and four miscarriages. Her past surgical history included a Caesarean section one year prior. Abdominal examination revealed an abdominal wall mass located laterally to the left of the umbilicus. She was subsequently referred for imaging.

Ultrasound images gathered using a high frequency linear transducer (Figure 1) revealed a well circumscribed, hypoechoic, heterogeneous, ovoid mass, in the midline infra-umbilical anterior abdominal wall, deep to skin and subcutaneous tissue, with no intra-abdominal extension. The mass was within the left rectus abdominis muscle and showed no

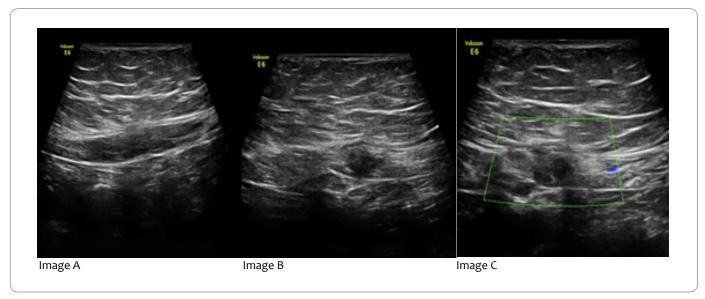

**Figure 1:** Initial ultrasound images (Images A, B&C) showing a hypoechoic heterogeneous mass in the left rectus abdominis muscle, with no intraperitoneal extension and no appreciable blood flow. A non-enhanced CT of the abdomen and pelvis (Figure 2) was

subsequently done which showed an area of hypodensity in the medial aspect of the left rectus abdominis muscle abutting the linea alba. There was no intraperitoneal extension and the overlying fat and remaining anterior abdominal wall were normal.

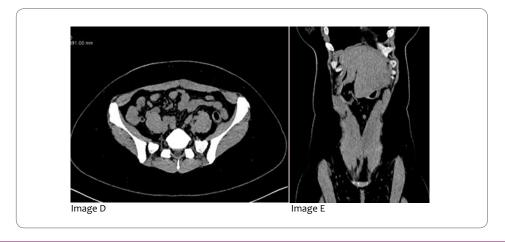

Citation: Fidel Rampersad et al. (2018). Abdominal Wall Endometrioma: A Case Report of The Clinical Presentation, Imaging Features, and Diagnosis. Int J Nep & Uro Dis, 2:1,01-05

**Figure 2:** Axial and coronal CT scan images (Images D&E) showing an ill-defined area of hypodensity in the medial left rectus abdominis muscle.

MRI of the abdomen and pelvis (Figures 3, 4, 5 and 6) was then

performed, and revealed a heterogeneous T1/T2 spindle shaped mass within the medial fibers of the left rectus abdominis muscle, just inferior to the umbilicus. This lesion demonstrated enhancement after administration of intravenous gadolinium.

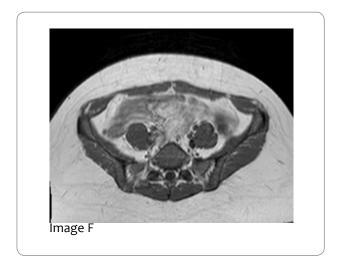

Figure 3: Axial T1 weighted MRI image (Image F) showing a subtle low signal T1 area of thickening within the medial aspect of the left rectus abdominis muscle.

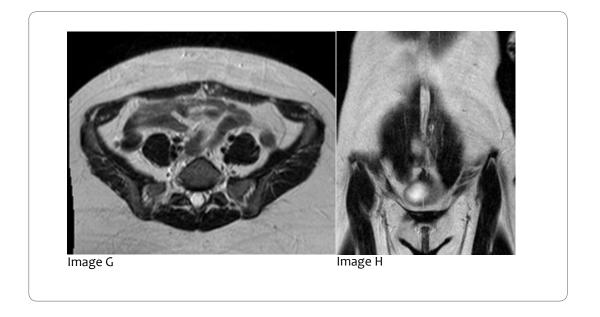

Figure 4: Axial and coronal T2 weighted MRI images (Images G&H) confirming a heterogeneous T2 left rectus abdominis muscle mass, with areas of more focal intra-lesional high T2 signal foci.

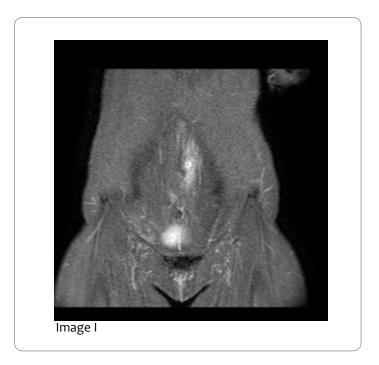

Figure 5: Coronal T1 fat-suppressed MRI (Image I) confirms the absence of fat within mass

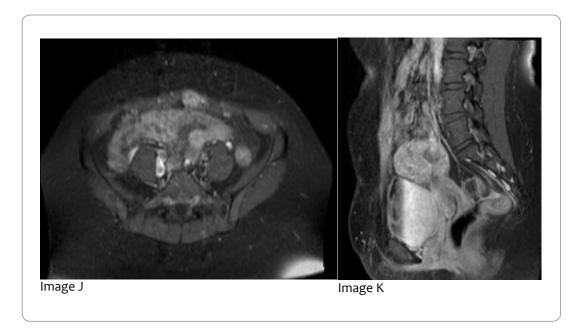

**Figure 6:** Axial and sagittal T1 fat-suppressed post-gadolinium MRI images (Images J&K) demonstrating diffuse enhancement of the left rectus abdominis muscle mass. Uterine fibroid noted in the sagittal image.

Under ultrasound guidance, the mass with biopsied using a 16-gauge core biopsy needle which confirmed the diagnosis of an abdominal wall endometrioma.

A conservative course of management was undertaken. The patient was placed on medroxyprogesterone acetate (©Depo-SubQProvera) 104mg injections once every three months. Ultrasoundexamination after the first three months of medical managementrevealed a reduction in the size of the abdominal wall endometrioma(Figure 7). The patient has also reported a significant reduction abdominal pain

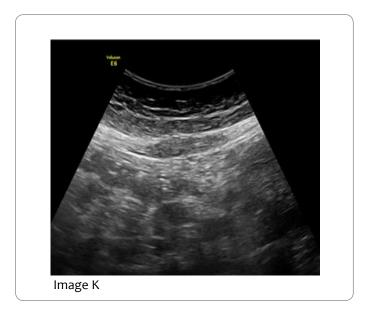

Figure 7: Post-treatment sagittal ultrasound image (Image K) showing a reduction in the size of the hypoechoic mass within the left rectus abdominis muscle.

#### Discussion

Endometriosis is defined as the presence of endometrial glandsand stroma outside the uterine cavity. Most commonly it occurs in the pelvis but can also occur at other sites including the bowel, diaphragm, and pleural cavity. Endometrioma is the term given to endometriosis when it forms a discrete mass. Localization to the anterior abdominal wall is extremely rare and occurs in 1.08-2% of cases following hysterectomy and 0.03-0.4% after cesarean section [4]. The pathogenesis involves the transplantation of endometriotic cells into the wound during surgery and their stimulation by estrogen [5].

Abdominal wall endometriomas typically present as a tender or painful mass near an incisional scar. Cyclical pain which corresponds to menstruation may be present. Sometimes, it can present as a painless expanding mass <sup>[6]</sup>.

In the absence of the pathognomonic history, the diagnosis can be difficult. Some differential diagnoses include abscess, incisional hernia, hematoma, lipoma, suture granuloma, sarcoma, desmoid tumor, lymphoma, or metastatic disease <sup>[6]</sup>.

Noninvasive imaging modalities including ultrasound, CT and MRI can help with diagnosis, but current literature lists ultrasound guided tissue sampling as a means of rapid, accurate, preoperative diagnosis <sup>[2]</sup>. Medical management with the oral contraceptive pill, gonadotropin-releasing hormone analogs and progesterone have shown limited success with a high recurrence on cessation of treatment. Wide local resection with clear margins is diagnostic and therapeutic and remains the mainstay of treatment <sup>[3]</sup>.

Patients usually have a good prognosis unless excision is incomplete. Malignant transformation is rare but has been reported in 0.3% to 1.0% of cases  $^{[7]}$ .

#### **Acknowledgments**

I would like to acknowledge the staff at Alexandra MRI, Eric Williams

Medical Sciences Complex and Caribbean Radiology Limited for their help in the acquisition of the images for this case report.

#### Consent

Patient consent was obtained

#### **Funding**

No funding was required for this case study. Competing and Conflicting Interests There was no competing and conflicting interest.

#### References

- 1. Upadhyaya P, Karak AK, Sinha AK, Kumar B, Karki S, AgarwalCS. Abdominal wall endometriosis. JNMA; Journal of The NepalMedical Association 2010 Apr-Jun; Vol. 49 (178), pp. 158-60.
- 2. Singh M, Sivanesan K, Ghani R, Granger K. Caesarean scar endometriosis. Archives of Gynecology and Obstetrics (2009) 279:217–210
- 3. Pikoulis E, Veltsista K, Diamantis T, Griniatsos J, Basios N, Avgerinos E, Marinos G, Kaliakmanis V. Abdominal scar endometriosisafter cesarean section: report of five cases. The West Indian Medical Journal 2011 Jun; Vol. 60 (3), pp. 351-353.
- 4. Gupta P, Gupta S. Scar Endometriosis: A Case Report with Literature review. Acta Medica Iranica. 2015 Dec; Vol. 53 (12), pp. 793-5.
- 5. Fatima K, Khanani S. Scar Endometriosis: an entity not to be forgotten. The Journal of The Pakistan Medical Association 2017 Jan; Vol. 67 (1), pp. 140-142.
- 6. Nissotakis C, Zouros E, Revelos K, Sakorafas GH. Abdominal wall endometrioma: A case report and review of the literature. AORN Journal 2010 Jun; Vol. 91 (6), pp. 730-42; quiz 743-5.
- 7. Matter M, Schneider N, McKee T. Cystadenocarcinoma of the abdominal wall following cesarean section: case report and review of the literature. Gynecol Oncol. 2003